



Plates 58a and 58b: Optic nerve head coloboma in an aphakic eye giving rise to leucocoria. The other eye in this 8 years boy is blind from dense untreated congenital cataract



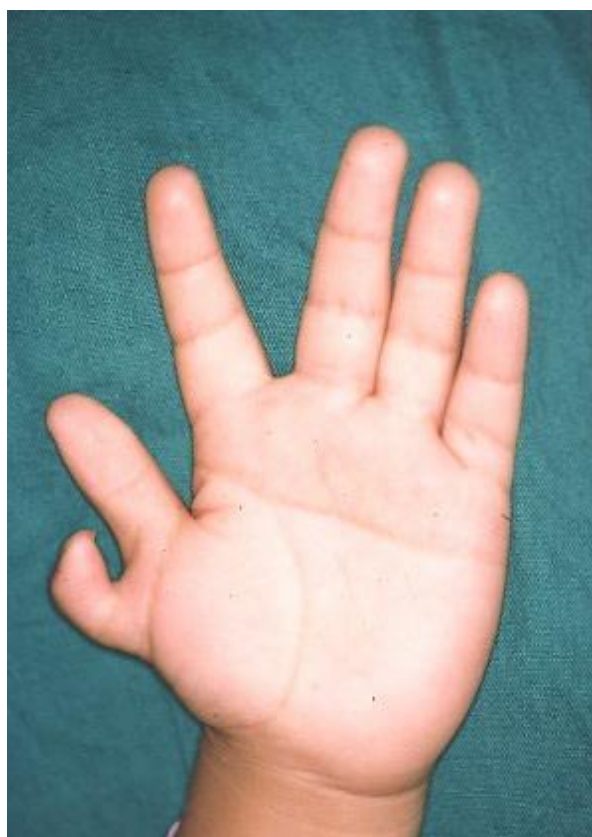

Plate 59: Extra digits were found in 4 patients in the series, 3 of whom had rod cone dystrophies (2 sibships) and the fourth was a syndromic case with myopia and undescended testicles. All patients were either mentally retarded or subnormal.